



PATIENT

Bailey Lieberman

SPECIES

Canine

BREED

Terrier Mix

SEX

MN

AGE

9 years

WEIGHT

18.6 #

INTERPRETED BY

Remo Lobetti, BVSc,
MMedVet (Med), PhD,
Dipl. ECVIM

IMAGING PERFORMED BY

Lara Wiseman, DVM

HOSPITAL NAME

Boca Midtowne Animal
Hospital

REFERRING VET

Dr Boazman

INVOICE

303492

DATE

10/19/22

PRESENTING CLINICAL SIGNS

History: Follow up for pancreatitis diagnosed 8/22. Doing well.

Physical Examination: N/A.

Urinalysis: N/A.

CBC: N/A.

Serum Biochemistry: N/A

Radiographic Findings: N/A.

ULTRASONOGRAPHIC EXAMINATION OF THE ABDOMEN

Urinary System

Full urinary bladder with a normal thickness and echogenic appearance of the wall. Normal anechoic urine with no sediment or uroliths evident.

Normal trigone area, proximal urethra, and iliac blood vessels.

Normal iliac lymph nodes. Ureters not visualized.

Normal renal size (left 4.4 cm, right 4.3 cm), echogenic appearance, cortico-medullary differentiation, pelvis, and capsule. Small non-obstructive renoliths (0.3 cm) in the right pelvis.

Reproductive System

Small hypoechoic prostate (0.8 cm).

Adrenal Glands

Normal shape, echogenic appearance, position, and size. Left 0.54 cm, right 0.6 cm.

Spleen

Normal size and echogenic appearance. Smooth homogenous parenchyma, regular curvilinear capsule, and normal vasculature. No evidence of inflammatory, neoplastic, infarction, or infiltrative changes noted.

Liver

Normal size, echogenic appearance, portal markings, and regular curvilinear capsule. No nodules or masses evident. Full gall bladder containing normal anechoic bile. Normal thickness and appearance of the gall bladder wall. Normal bile duct.



PATIENT

Bailey Lieberman

SPECIES

Canine

BREED

Terrier Mix

SEX

MN

AGE

9 years

WEIGHT

18.6 #

INTERPRETED BY

Remo Lobetti, BVSc,
MMedVet (Med), PhD,
Dipl. ECVIM

IMAGING PERFORMED BY

Lara Wiseman, DVM

HOSPITAL NAME

Boca Midtowne Animal
Hospital

REFERRING VET

Dr Boazman

INVOICE

303492

DATE

10/19/22

Gastrointestinal

Normal appearance of the gastro-esophageal junction, stomach, duodenum, small intestine, ileo-cecal junction, and colon with no loss of layering, normal wall thickness (duodenum 0.38 cm, jejunum 0.25 cm) and peristaltic activity, and no distension of the lumen.

Pancreas

Normal size (right 1.1 cm) and echogenic appearance. Normal echogenic appearance of the mesentery and fat surrounding the pancreas.

Free Abdomen

No mesenteric lymphadenomegaly.
No ascites.

ULTRASONOGRAPHIC FINDINGS

Primary findings:

- None.

Secondary findings:

- Renoliths.

INTERPRETATION OF THE FINDINGS & FURTHER RECOMMENDATIONS

The previous abnormality that was present in the body of the pancreas has resolved.

As there has been no change in the size of the renoliths, they can be considered as an incidental finding.



PATIENT

Bailey Lieberman

SPECIES

Canine

BREED

Terrier Mix

SEX

MN

AGE

9 years

WEIGHT

18.6 #

INTERPRETED BY

Remo Lobetti, BVSc,
 MMedVet (Med), PhD,
 Dipl. ECVIM

IMAGING PERFORMED BY

Lara Wiseman, DVM

HOSPITAL NAME

Boca Midtowne Animal
 Hospital

REFERRING VET

Dr Boazman

INVOICE

303492

DATE

10/19/22

IMAGES

Pancreas (8/22)



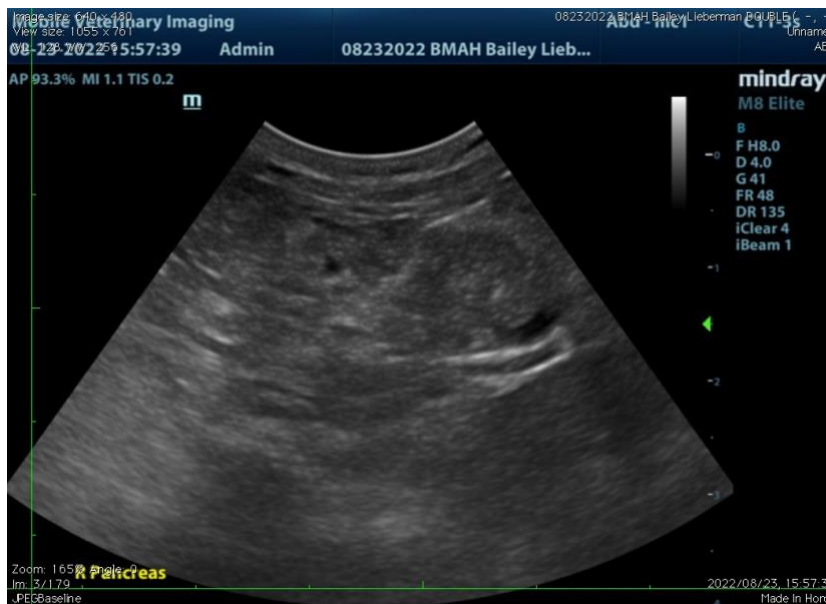

Pancreas (10/18)





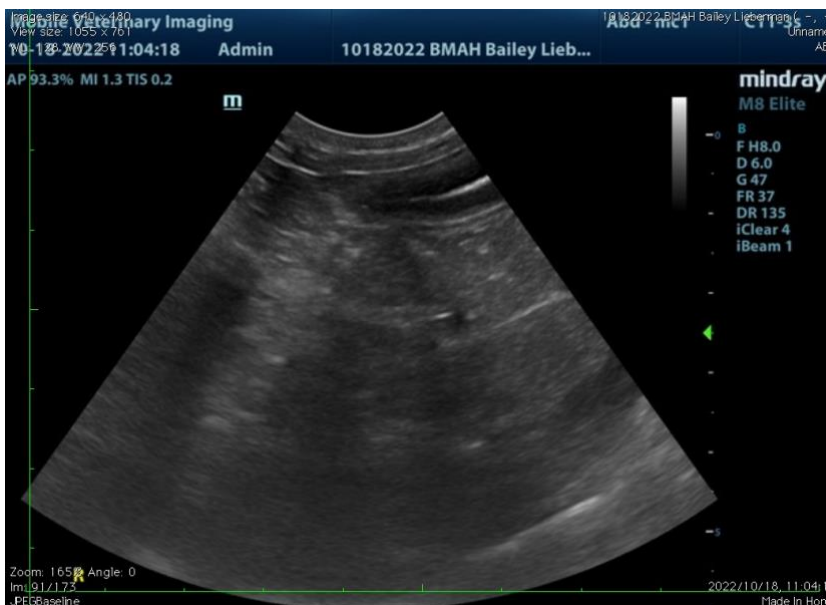

PATIENT

Right kidney

Bailey Lieberman

SPECIES

Canine

BREED

Terrier Mix

SEX

MN

AGE

9 years

WEIGHT

18.6 #



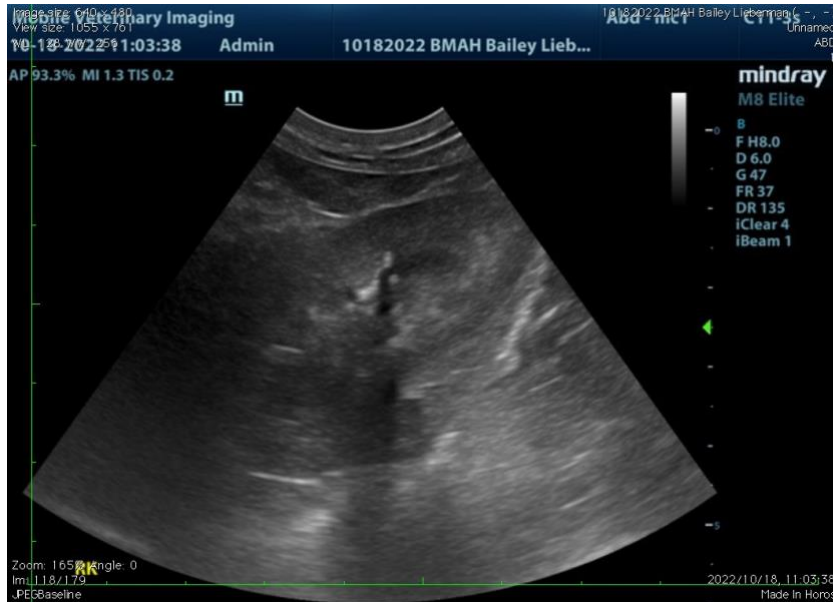

INTERPRETED BY

Remo Lobetti, BVSc,
MMedVet (Med), PhD,
Dipl. ECVIM

The information and recommendations provided are based on the images presented by the referring veterinarian. No evaluation can be communicated regarding pathology that was not visible in the image/video clips provided.

Thank you for this referral. If the clinical or image interpretation does not parallel your findings or if I can be of any further assistance please contact me.

Remo Lobetti, BVSc, MMedVet (Med), PhD, Dipl. ECVIM (Internal Medicine)
rlobetti@mweb.co.za

IMAGING PERFORMED BY

Lara Wiseman, DVM

HOSPITAL NAME

Boca Midtowne Animal
Hospital

REFERRING VET

Dr Boazman

INVOICE

303492

DATE

10/19/22